

Radial Tear

FIG. 1A

Suture Repair + Resection

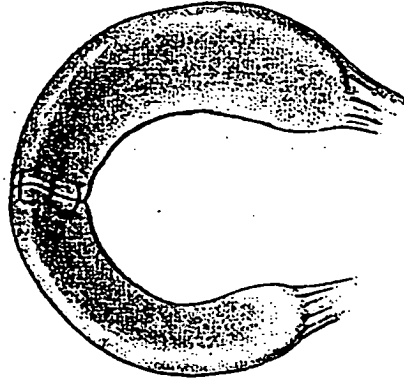

FIG. 1B



Triple Bucket Handle Tear

FIG. 1C



Suture Repair and Resection

FIG. 1D



CMI-II Meniscus

FIG. 2B

FIG. 2A



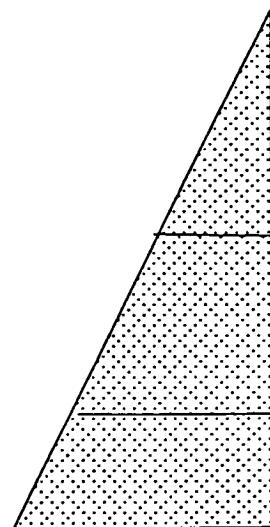

Zone:

1

2

3

- Zone 1: Outer, vascularized zone- "repairable"
- Zone 2: Middle, semi- vascularized- "irrepairable"
- Zone 3: Inner, avascular zone- "irrepairable"



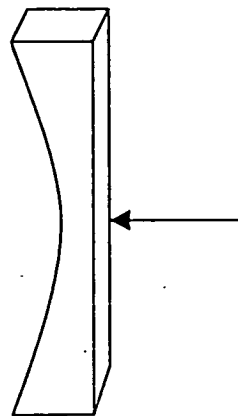

Collagen
Thickness
1-3 mm

FIG. 3A

FIG. 3B



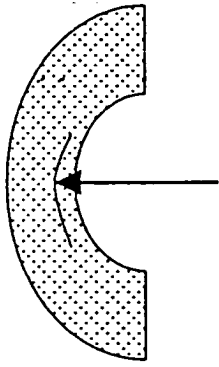

Longitudinal
Tear in Avascular Area

FIG. 4A

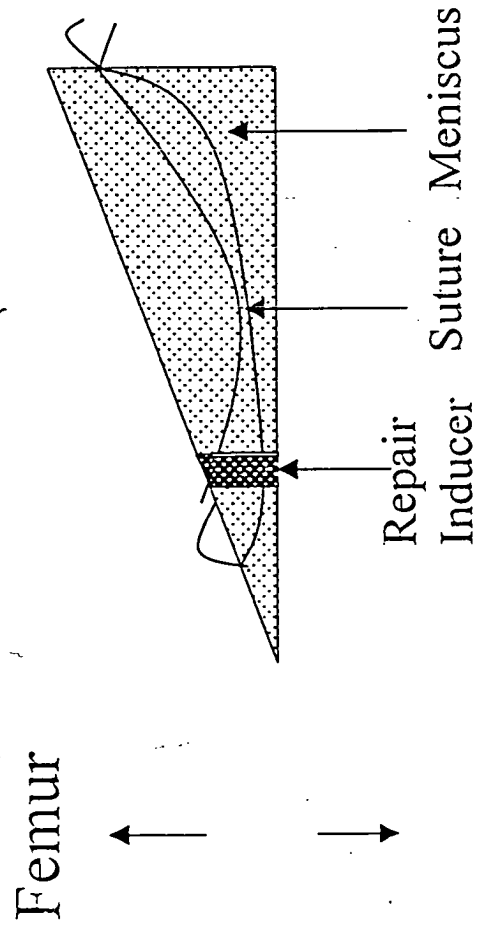

FIG. 4B

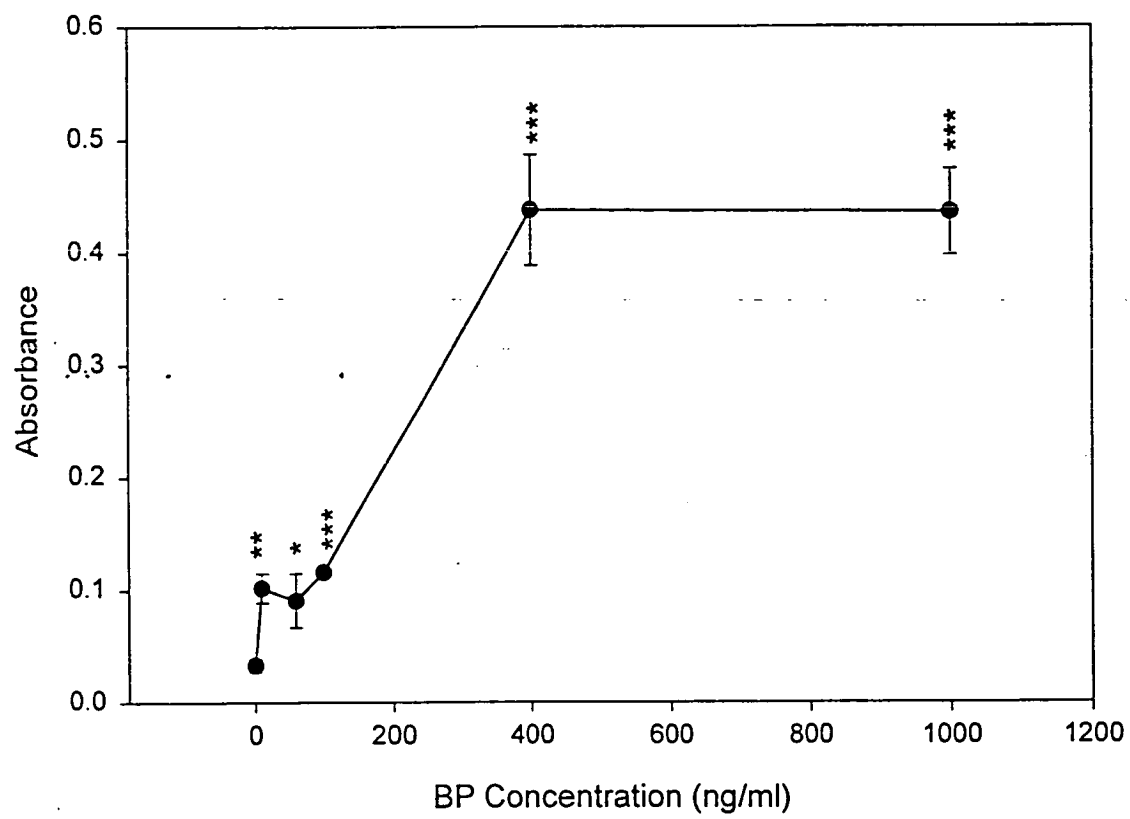

FIG. 5

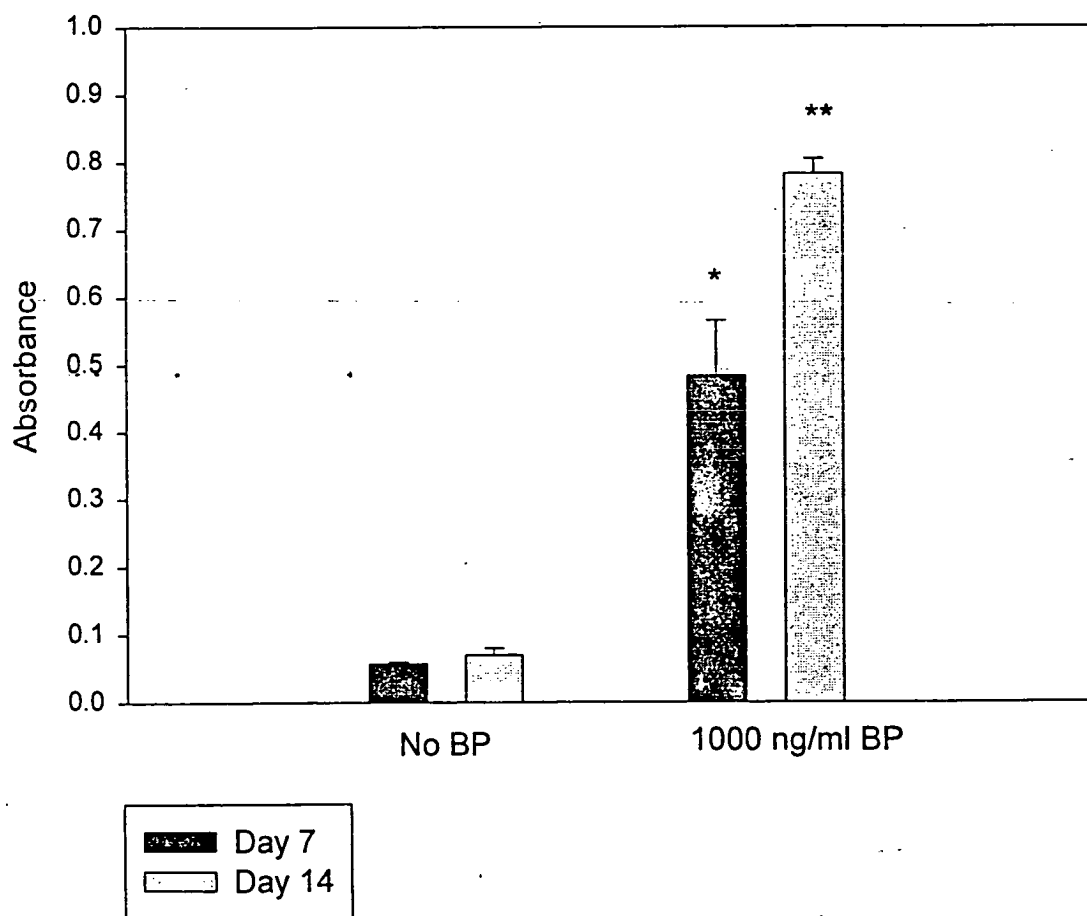

FIG. 6

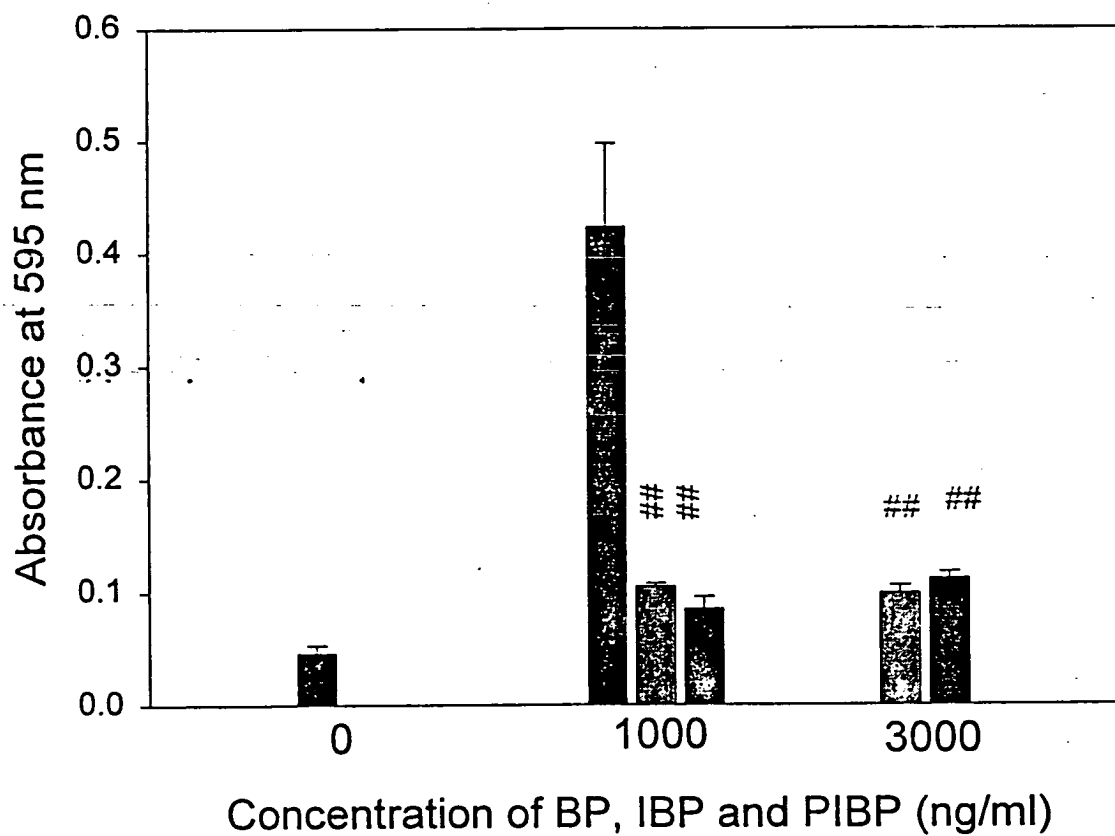

##P<0.005

FIG. 7

FIG. 8

Meniscus Rim



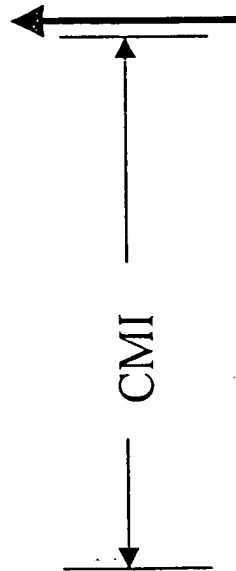

Sheet

FIG. 8